CONTINUING MEDICAL EDUCATION ΣΥΝΕΧΙΖΟΜΕΝΗ ΙΑΤΡΙΚΗ ΕΚΠΑΙΔΕΥΣΗ

Hematology Quiz - Case 2

A 56-year-old man was admitted to our hospital because of back pain, headache, visual disturbances, and gum bleeding during the last 5 days. On physical examination the patient was pale and sleepy, while several ecchymoses were seen in his arms. His heart, lungs, abdomen and lymph nodes were normal. The full blood count showed a normocytic anemia (Hb 9.9 g/dL, MCV 91 fL), thrombocytopenia (platelet count of $82\times10^9/L$) and normal white blood cell $(8.2\times10^9/L)$ and differential counts. Blood biochemistry revealed an elevated serum creatinine (3.2 mg/dL), severe hypercalcemia (16 mg/dL) and hypoalbuminemia (2.9 g/L). Protein electrophoresis and immunoelectrophoresis revealed a monoclonal IgAñ peak of 68 g/L. Beta2-microglobulin was also elevated (12.7 mg/L). The chest radiograph, computed tomography of the brain that was performed in the emergency department and radiography of the skull were normal. MRI of the lumbar spine showed diffuse infiltration of the bone marrow by malignant cells and multiple osteolytic lesions.

A few abnormal cells of plasmacytic morphology were found in the peripheral blood. In the bone marrow aspiration smears, numerous large atypical plasma cells with multiple nucleoli, at a proportion of 60% of the total nucleated cell population, were observed (figures 1–3). A trephine marrow biopsy displayed highly pleomorphic cells with coarse clockface-like chromatin and eccentric cytoplasm. Immunophenotypic study showed a moderate expression of CD56, CD45 and CD10 antigen and a dim positivity of CD138 and cytoplasmic lambda

ARCHIVES OF HELLENIC MEDICINE 2007, 24(5):511 APXEIA EAAHNIKH Σ IATPIKH Σ 2007, 24(5):511

- J. Meletis,1
- A. Sarantopoulos.1
- S. Masouridi, 1
- T. Chatzileonida,1
- C. Bomboris,1
- Y. Dalamagas,1
- P. Diamantopoulos,1
- G. Andreopoulos,1
- K. Korovesis,1
- M. Tsironi,1
- E. Variami,1
- N. Viniou,1
- E. Terpos²

¹First Department of Internal Medicine, National and Kapodistrian University of Athens, School of Medicine, "Laiko" General Hospital, Athens ²Department of Medical Research, 251 General Air Force Hospital, Athens, Greece

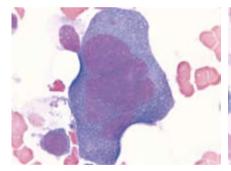

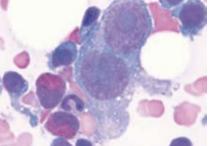

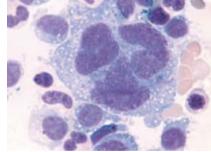

light chain. Karyotyping showed hyperploidy (92, XY) with several numerical and structural abnormalities.

The diagnosis was established and the patient was given a combination of chemotherapy plus high dose dexamethasone. The symptoms improved and the full blood counts were reversed to normal. Patient achieved a partial response and was planned for high dose therapy with autologous stem cell support. Unfortunately, during the 4th course of his treatment the patient died due to septicemia.

Comment

In some cases of multiple myeloma bone marrow contains plasmablasts with a more immature appearance usually containing a central nucleus, fine chromatin network and well visible nucleoli, less cytoplasm (hyperbasophilic) as compared to preplasmacytes and less well visible perinuclear halo. The preplasmacytes as well

as the plasmablasts present a cytoplasmic/nuclear asynchrony and numerous abnormalities; patients may often present a uniformity of a cellular subject while frequently they present an adequate heterogeneity of plasmacytic population. At times some large sized immature plasmacytes are present with multiple and numerous nuclei, abnormality of chromatin appearance, polyploidy and cytoplasmic abnormalities, with a very malignant appearance assuming the appearance of anaplastic myeloma (particular value when the plasmacyte percentage is low).

Corresponding author:

J. Meletis, National and Kapodistrian University of Athens, School of Medicine, First Department of Internal Medicine, "Laiko" General Hospital, GR-11527 Athens, Greece, Tel.:+30210 7466206, Fax:+30210 7788830, e-mail: imeletis@cc.uoa.gr

Diagnosis: Anaplastic myeloma