## CONTINUING MEDICAL EDUCATION ΣΥΝΕΧΙΖΟΜΕΝΗ ΙΑΤΡΙΚΗ ΕΚΠΑΙΔΕΥΣΗ

## **Medical Imaging Quiz - Case 6**

A 51-year old male presented with a one-month history of abdominal pain and diarrhea (2-3 episodes daily, with blood [red coloured] in the feces). He also had hemorrhoids, and so he thought that these were the reason for the blood.

On CT scanning of the whole abdomen, an inflammatory mass with cystic and solid characteristics was seen, arising from the region of the caecum and appendix and extending to the peritoneum and right iliopsoas muscle. CT also showed lymphadenopathy next to the mass (figures 1–5).

The patient underwent resection of the diseased bowel (right hemicolectomy and ileotransverse anastomosis occluded). ARCHIVES OF HELLENIC MEDICINE 2009, 26(2):278-279 ΑΡΧΕΙΑ ΕΛΛΗΝΙΚΗΣ ΙΑΤΡΙΚΗΣ 2009, 26(2):278-279

S. Mylona,

S. Kabanarou,

S.Tanteles,

L. Thanos

Department of Computed Tomography, "Sotiria" General Hospital of Chest Diseases, Athens, Greece

Histological examination of the operational specimen showed actinomycosis lesions of the perienteric fat, consisting of a severe granulomatous reaction with many histiocytes, polykaryocytes and gigantocytes. The lesions arose from a region of perforated diverticulum. The lymph nodes next to the lesion showed cortex hyperplasia.

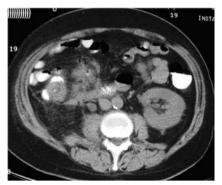

Figure 1. CT of the abdomen. Mass at the terminal ileum invading the surrounding mesenteric fat.

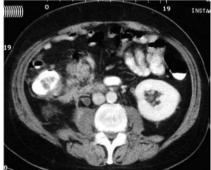

Figure 2. CT of the abdomen after intravenous contrast medium. Mass at the terminal ileum invading the surrounding mesenteric fat.

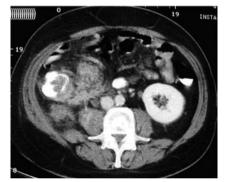

Figure 3. CT of the abdomen after intravenous contrast medium (lower level). Mass at the terminal ileum invading the surrounding mesenteric fat. Haziness of the paranephric fat.

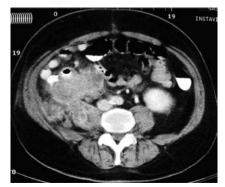

contrast medium. Mass which uptakes contrast medium, infiltrating the right iliopsoas muscle.

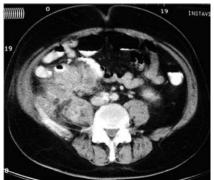

**Figure 4.** CT of the abdomen after intravenous **Figure 5.** CT of the abdomen after intravenous contrast medium. Mass which uptakes contrast medium, infiltrating the right iliopsoas muscle.

MEDICAL IMAGING QUIZ - CASE 6 279

## Comment

Abdominal actinomycosis may mimic cancer or inflammatory bowel disease. It is difficult to diagnose preoperatively, and often requires surgical removal of the diseased tissue. It is a chronic progressive disease caused by Actinomyces israelii, an anaerobic, Gram-positive bacteria, which is often found as a harmless saprophyte in the oral cavity and gastrointestinal tract (always at the appendix and colon).

These organisms are opportunistic human pathogens. It seems that infection occurs after the mucosal surface is breached by disease, perforation or trauma. When the mucosal barrier is broken, actinomyces may cause multiple abscess formation, draining sinuses, abundant granulation, dense fibrous tissue, abdominal involvement (in 20% of cases), or mass lesion (rarely).

The clinical features of the infection depend on the organ that involved. The most common symptoms are fever and leukocytosis. Early diagnosis is very important to minimise the morbidity of this disease and the treatment of choice is high dose intravenous penicillin.

Direct spread into adjacent tissue is commonly the primary route of propagation after penetration of the organism through the mucosal barrier. Therefore infiltration has been well described as one of the important radiological characteristics of this infection.

Computed tomography (CT) is useful for determining the anatomical relationships of the disease and for monitoring the effectiveness of treatment.

CT scanning can show bowel wall thickening (concentric or eccentric), bowel contrast enhancement (homogenous or heterogeneous), perienteric infiltration, the presence of a mass (cystic, predominantly cystic, mainly solid or solid), lymphadenopathy, the presence of ascites, and bowel obstruction.

This case shows that when an infiltrative and inflammatory mass is detected on CT, the differential diagnosis must include abdominal actinomycosis.

## References

- 1. LEE IJ, HA HK, PARK CM, KIM JK, KIM JH, KIM TK ET AL. Abdominopelvic actinomycosis involving the gastrointestinal tract: CT features. *Radiology* 2001, 220:76–80
- YAGUES JF, MARTINEZ SA, SANDS LR, HELLINGER MD. Pelvic actinomycosis presenting as malignant large bowel obstruction:
   A report and a review of the literature. Am Surg 2000, 66:85–90
- 3. HAI M, NASSER G, LOBERANT N, COHEN I, NESSER E, EITAN A. Pelvic actinomycosis presenting as ureteric and rectal stricture. *Dig Surg* 2000, 17:414–417
- LIPPES J. Pelvic actinomycosis: A review and preliminary look at prevalence. Am J Obstet Gynecol 1999, 180:265–269
- SCRIBNER DR Jr, BALDWIN J, JOHNSON GA. Actinomycosis mimicking a pelvic malignancy: A case report. *J Reprod Med* 2000, 45:515–518

Corresponding author:

L. Thanos, Department of Computed Tomography, "Sotiria" General Hospital of Chest Diseases, 152 Mesogeion Ave., GR-115 27 Athens, Greece

e-mail: loutharad@yahoo.com