## CONTINUING MEDICAL EDUCATION ΣΥΝΕΧΙΖΟΜΕΝΗ ΙΑΤΡΙΚΗ ΕΚΠΑΙΔΕΥΣΗ

## Surgery Quiz – Case 32

An 86-year-old female presented to the emergency department due to a large anterior neck mass with overlying-skin ulceration and bleeding. The patient submitted 18-years prior to right-hemithyroidectomy for stage I/pT1bpN0M0 low-risk papillary thyroid cancer (PTC) followed 1-year after by completion thyroidectomy plus right central-neck dissection for stage III/ pT1pN1M0 intermediate risk PTC recurrence; no adjuvant radioactive iodine (RAI) and no follow-up applied based on patient's decision. Clinical examination revealed a large, freely-mobile, non-tender, soft anterior neck mass covered by a network of enlarged veins with multiple skin ulcerations (fig. 1). The patient was under levothyroxine-treatment; thyroid-function and serum Tg-antibodies were normal, serum Tg was 237 ng/mL. Neck-ultrasound depicted a U5 (malignant) 81×42×55 mm solid hypoechoic nodule with irregular outline, microcalcifications and increased intranodular vascularity; fine-needle aspiration (FNA) was suggestive of PTC. Computed tomography (CT) revealed a solid irregular with increased vascularity thyroid-bed nodule without lymph-node involvement (fig. 2). PET (Positron emission tomography)/CT revealed extensive metastization into lung.

Is there a role for surgery?

## Comment

Non-invasive palliative treatment was initially decided based on patient's advanced age and extensive metastatic disease. However, as active bleeding from the ulcerated skin surface didn't respond to

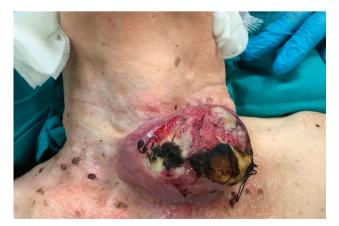

Figure 1

ARCHIVES OF HELLENIC MEDICINE 2021, 38(3):427–428 APXEIA ΕΛΛΗΝΙΚΗΣ ΙΑΤΡΙΚΗΣ 2021, 38(3):427–428

K. Boulas,

M. Nathanailidou,

A. Paraskeva,

A. Triantafyllidis,

E. Kyriakidou,

K. Chatzipourganis,

A. Hatzigeorgiadis

Department of General Surgery, General Hospital of Drama, Drama, Greece

local silver nitrate treatment, salvage resection of the large thyroid bed PTC recurrence performed without complications (figures 3, 4). In conclusion, salvage surgery seems to be a safe and effective op-

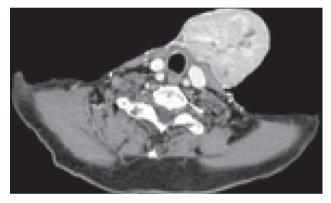

Figure 2

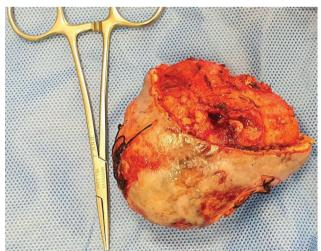

Figure 3

428 K. BOULAS et al

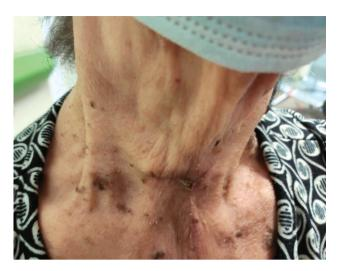

Figure 4

tion for local palliative treatment of late thyroid bed recurrence in metastatic papillary thyroid carcinoma.

## References

- FILETTI S, DURANTE C, HARTL D, LEBOULLEUX S, LOCATI LD, NEW-BOLD K ET AL. Thyroid cancer: ESMO clinical practice guide-lines for diagnosis, treatment and follow-up. *Ann Oncol* 2019, 30:1856–1883
- 2. PERROS P, BOELAERT K, COLLEY S, EVANS C, EVANS RM, BA GG ET AL. Guidelines for the management of thyroid cancer. *Clin Endocrinol (Oxf)* 2014, 81(Suppl 1):1–122

Corresponding author:

K. Boulas, Department of General Surgery, General Hospital of Drama, Drama, Greece e-mail: boulaskonstantinos@gmail.com